



#### Introduction

Cerebral aneurysm rupture accounts for 80% of nontraumatic SAH and has a high rate of complications and death. Endovascular coiling embolization of the aneurysm is a basic method for aneurysm exclusion from circulation to prevent a repeated rupture.

## Purpose

The main purpose of this presentation is to share the results of a series of cases that underwent aneurysm coiling for aneurysmal SAH.

# **Material and methods**

The study represents a series of patients who underwent aneurysm coiling for the treatment of SAH. Before intervention the patients were assessed based on different scales. Outcome criteria were assessed at 3 and 6 months.

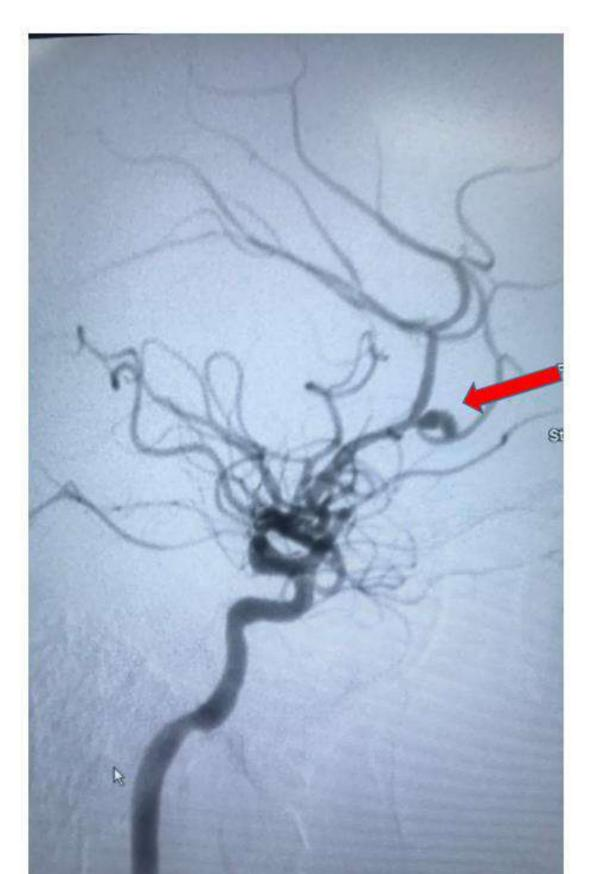

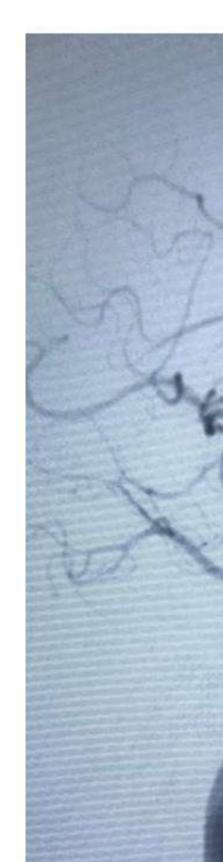

Fig.1 Preoperative and postoperative images showing complete occlusion of the aneurysm

# CONSACRAT ANIVERSĂRII A 75-A DE LA FONDAREA USMF "NICOLAE TESTEMIȚANU" **ENDOVASCULAR COILING EMBOLIZATION OF CEREBRAL ANEURYSMS: A CASE SERIES STUDY**

Preguza Ion<sup>1,2</sup>, Zapuhlih Grigore<sup>1,2</sup>, Davidov Ghenadie<sup>2</sup>, Galearschi Vasile<sup>1</sup>, Ribac Nicu<sup>1</sup>, Mindrigan Eugeniu<sup>1</sup> <sup>1</sup> State University of Medicine and Pharmacy "Nicolae Testemitanu" <sup>2</sup> Institute of Neurology and Neurosurgery "Diomid Gherman"

> Conclusions Considering minimal invasiveness of endovascular coiling of an brain aneurysm for a patient, than neurosurgical clipping, we conclude that implementation of this technique will improve the quality of patient care and improve clinical results.

Corresponding author: Ion Preguza; tel. +373 695 88 314; email: ion\_preguza@yahoo.com

## Results

All the patients were initially evaluated with an angiographic study (CT angio or angiography) for planning the intervention. Coiling and baloon-assisted coiling were procedures used in the majority of cases. The majority of cases were successfully and the patients were discharged in a mRS score below 3.

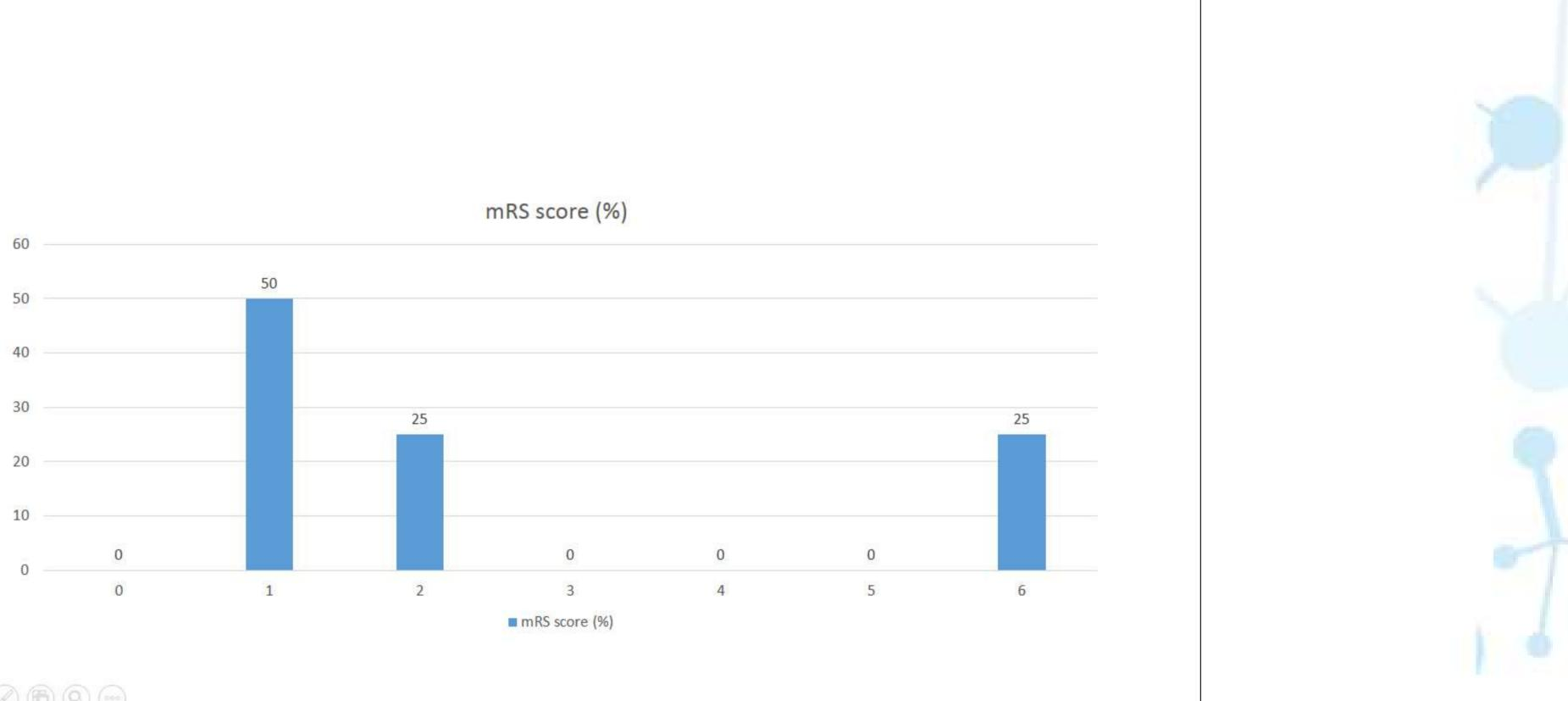

**Fig.2** 3-month follow up chart showing overall good results.

# Keywords

SAH, aneurysm, coiling

